ABA:1982

OB anterior

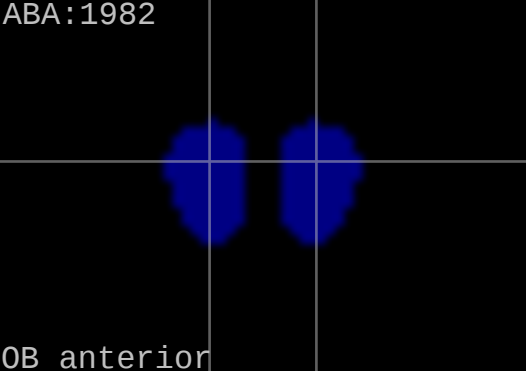

A brain scan image, likely a PET or SPECT scan, showing two distinct blue-colored lobes of activity. The lobes are positioned symmetrically on either side of a central vertical line, which is part of a white crosshair grid. The background is black. The text 'ABA:1982' is in the top left, and 'OB anterior' is in the bottom left.