

ABA: 583876

S0

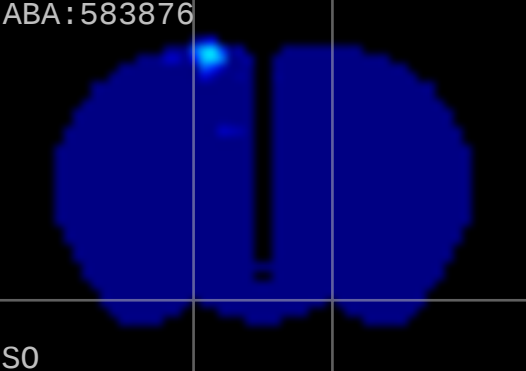

A blue brain scan image, possibly an MRI or PET scan, showing a cross-section of a brain. The image is predominantly blue with a darker blue vertical line running down the center. A horizontal line intersects this vertical line near the bottom. A bright blue spot is visible in the upper left quadrant, near the top edge of the brain. The text "ABA: 583876" is in the top left corner, and "S0" is in the bottom left corner.