ABA:67978661

Cb vermis

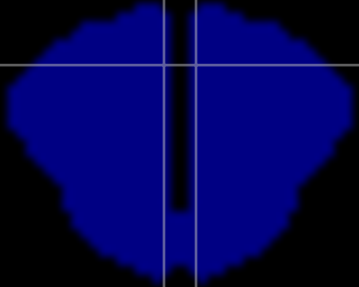

A coronal brain slice with a blue-colored cerebellar vermis. The image is divided into four quadrants by a horizontal and a vertical white line. The blue region is symmetrically located in the posterior-inferior part of the brain slice.