ABA:68410273

A posterior

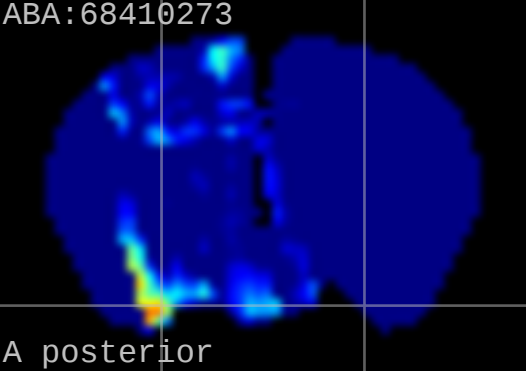

A brain scan image, likely a PET or SPECT scan, showing a localized area of high activity (yellow/orange) in the lower-left quadrant, with the rest of the brain in blue. The image is overlaid with a white crosshair.