ABA: 68499063

ventral S

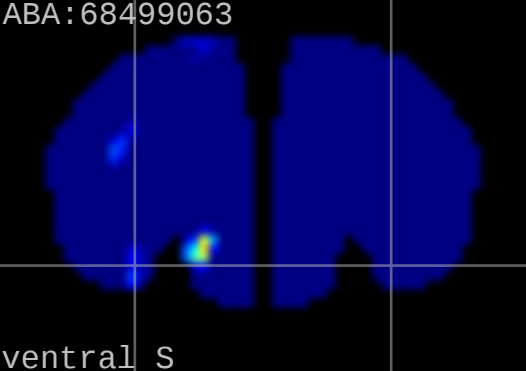

A brain scan image, likely a PET or SPECT scan, showing a localized area of high activity (yellow/red) in the ventral region, overlaid on a blue brain template. The image is divided into four quadrants by a vertical and horizontal white line. The text "ABA: 68499063" is in the top left, and "ventral S" is in the bottom left.