ABA: 68523162

ventral S

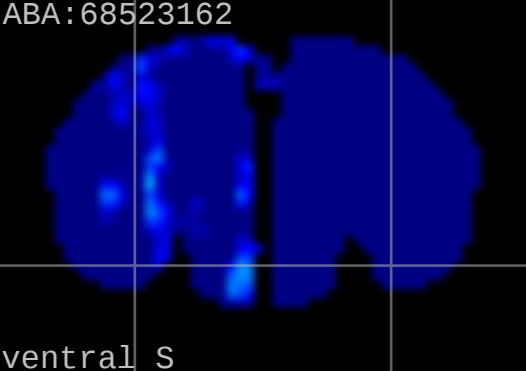

A brain scan image, likely an fMRI or PET scan, showing a blue highlighted region in the ventral area. The image is overlaid on a black background with a white grid. The text "ABA: 68523162" is in the top left, and "ventral S" is in the bottom left.