ABA: 68546482

SCN

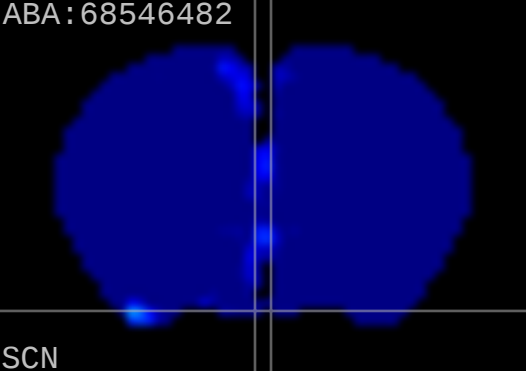

A coronal brain scan image, likely a PET or SPECT scan, showing two hemispheres. The image is divided into four quadrants by a vertical and a horizontal white line. The left hemisphere (viewer's left) shows a blue signal, with a brighter spot near the bottom. The right hemisphere (viewer's right) also shows a blue signal. The label 'ABA: 68546482' is in the top left corner, and 'SCN' is in the bottom left corner.