ABA: 68666882

S0

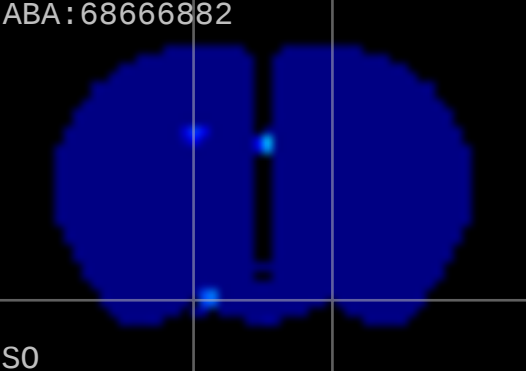

A blue brain scan image, possibly an MRI or PET scan, showing a cross-section of a brain. The image is centered and has a dark blue background. A white grid is overlaid on the image, with a vertical line and a horizontal line intersecting at the center. There are three bright spots: one in the upper left quadrant, one in the upper right quadrant, and one in the lower left quadrant. The text 'ABA: 68666882' is in the top left corner, and 'S0' is in the bottom left corner.