ABA: 6866772

Cb lobe

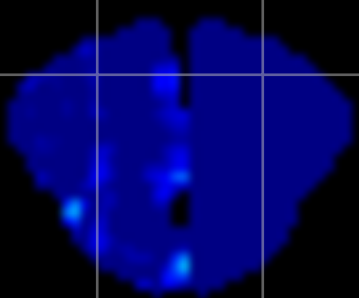

A brain scan image, possibly a PET or SPECT scan, showing a blue highlighted region. The image is overlaid with a white grid. The text "ABA: 6866772" is in the top left, and "Cb lobe" is in the bottom left. The blue region is roughly circular and centered, with some internal structure visible.