ABA: 68744432

SCN

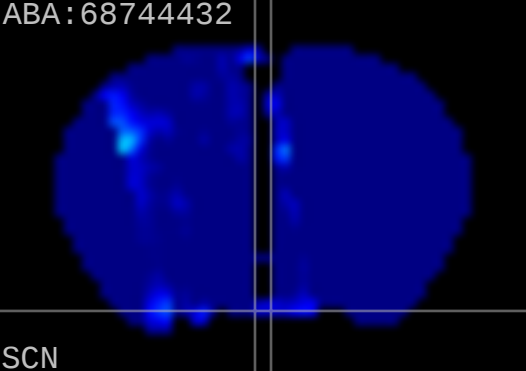

A coronal brain scan image, likely a PET or SPECT scan, showing a blue highlighted region in the left hemisphere. The image is divided into four quadrants by a vertical and a horizontal white line. The text "ABA: 68744432" is in the top-left quadrant, and "SCN" is in the bottom-left quadrant. The blue region is located in the upper-left quadrant, with some smaller blue spots in the lower-left and lower-right quadrants.