ABA: 68744480

VA/VL

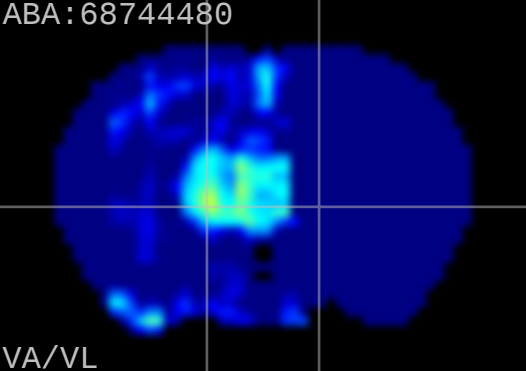

A brain scan image, likely a PET or SPECT scan, showing a central bright yellow and cyan region, surrounded by blue and black areas. A white crosshair is overlaid on the image.