ABA: 68745588

A posterior

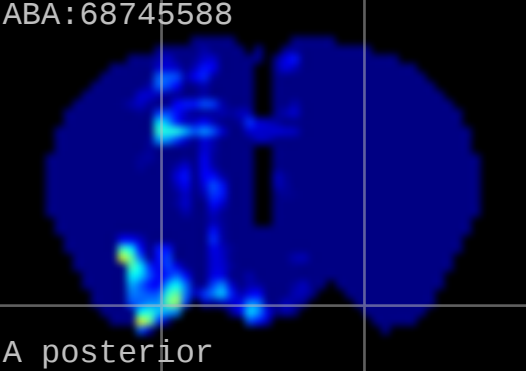

A brain scan image, likely a PET or SPECT scan, showing a cross-section of the brain. The image is predominantly blue, indicating low activity, with some yellow and green areas indicating higher activity. The image is divided into four quadrants by a vertical and a horizontal line. The text 'ABA: 68745588' is in the top left and 'A posterior' is in the bottom left.