ABA:68797810

A posterior

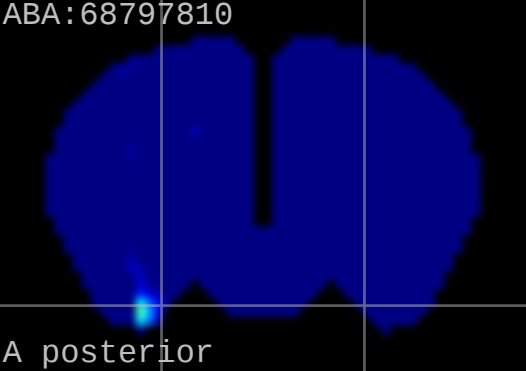

The image displays a cross-sectional brain scan, likely an MRI or PET scan, with a blue highlighted region in the lower-left quadrant. A vertical white line and a horizontal white line intersect at the center of the brain, dividing it into four quadrants. The text 'ABA:68797810' is located at the top left, and 'A posterior' is at the bottom left.