ABA: 68798049

ME



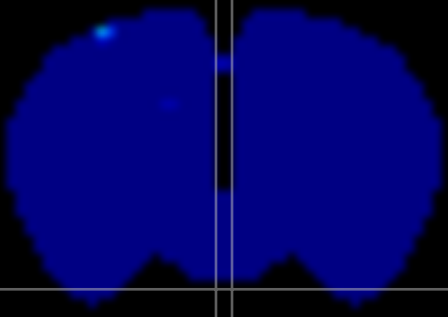

This PET scan image displays a coronal section of the brain. The image is predominantly blue, indicating low levels of metabolic activity. A distinct, localized area of increased activity is visible in the upper left quadrant, highlighted by a small cluster of yellow and red pixels. The brain's anatomical structure is roughly outlined by the blue area. A vertical white line runs down the center of the image, and a horizontal white line runs across the middle, intersecting at the center of the brain.