ABA: 69013615

ventral S

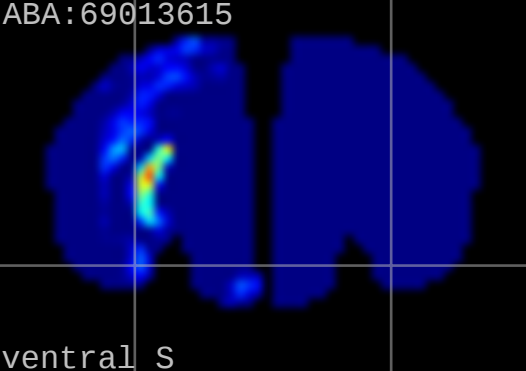

A brain scan image, likely an fMRI or PET scan, showing a cross-section of the brain. The image is predominantly blue, indicating low activity. A small, localized area of high activity is visible in the left hemisphere, colored in yellow and red. The image is labeled 'ABA: 69013615' at the top and 'ventral S' at the bottom.