ABA: 69014901

VMH



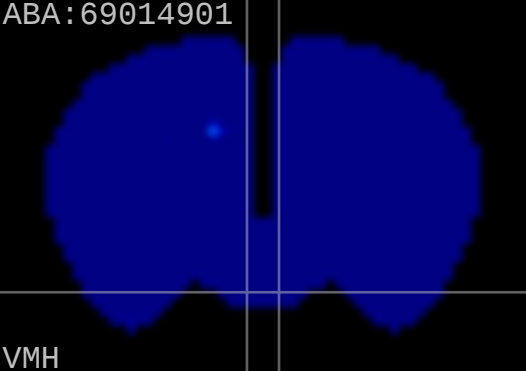

The image shows a coronal section of a brain. A large, irregularly shaped region in the left hemisphere is highlighted in a solid blue color. This region is roughly circular and occupies the majority of the left half of the brain slice. A small, bright blue spot is visible within this blue region, located towards the anterior and medial side. The rest of the brain slice is black. A vertical white line runs down the center of the image, and a horizontal white line runs across the middle, intersecting at the center of the brain slice.