ABA: 69113937

A anterior

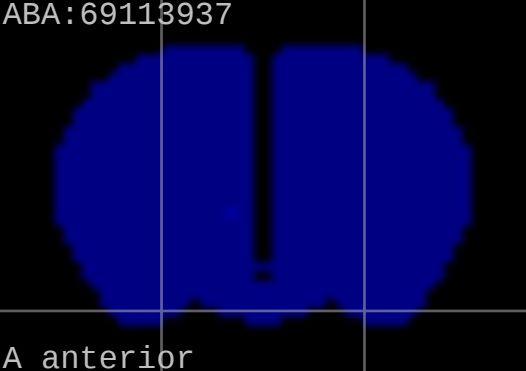

A blue brain scan image, likely a coronal section, showing the internal structure of the brain. A vertical white line runs through the center, and a horizontal white line intersects it. The brain tissue is represented in a solid blue color against a black background.