ABA: 69170300

SCN



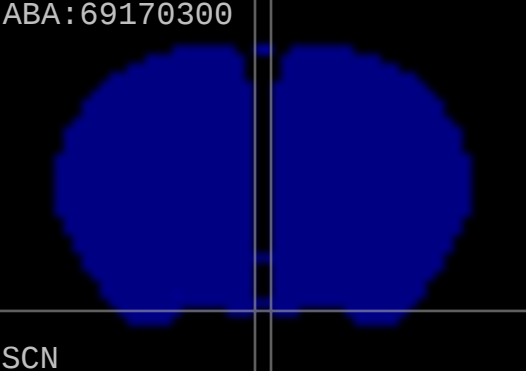

The image shows a coronal section of a brain, likely from a rodent, with two large, symmetrical blue regions of interest. These regions are located in the lateral areas of the brain, possibly representing the suprachiasmatic nucleus (SCN) or similar structures. The brain is centered on a vertical axis, and the blue regions are positioned symmetrically on either side of this axis. The background is black, and the brain tissue is a light gray color.