ABA: 69202454

LH

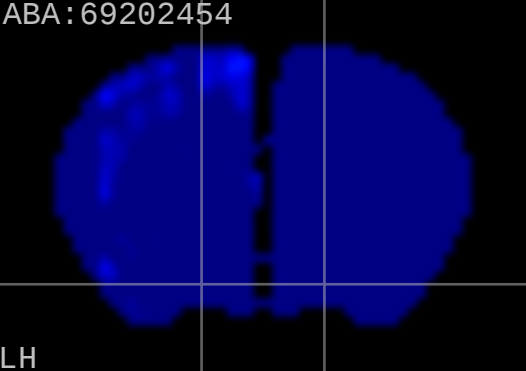

A coronal brain scan image, likely an MRI, showing a cross-section of the brain. The image is predominantly black, with a bright blue highlighted region in the left hemisphere (viewer's left). The brain is divided into four quadrants by a vertical white line and a horizontal white line. The label 'ABA: 69202454' is in the top left corner, and 'LH' is in the bottom left corner.