ABA: 69237065

ventral S



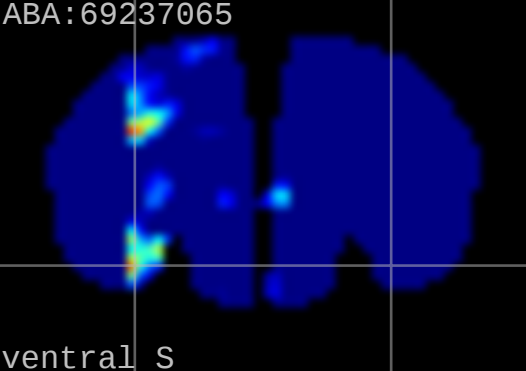

A brain scan image, likely an fMRI or PET scan, showing a cross-section of the brain. The image is predominantly blue, indicating low activity. There are two distinct areas of higher activity, shown in yellow and red, located in the ventral region of the brain. The text 'ABA: 69237065' is visible in the top left corner, and 'ventral S' is visible in the bottom left corner. A white crosshair is overlaid on the image.