ABA: 69261395

SCN



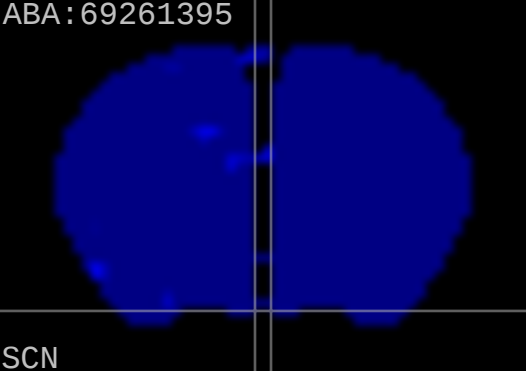

The image shows a coronal section of a brain, likely from a rodent, with a blue highlighted region in the left hemisphere. The brain is centered on a vertical line, and a horizontal line crosses it. The blue area is located in the upper-left quadrant, roughly between the vertical line and the left edge, and between the horizontal line and the top edge. The rest of the brain is dark, and the background is black.