ABA: 69262322

VA/VL

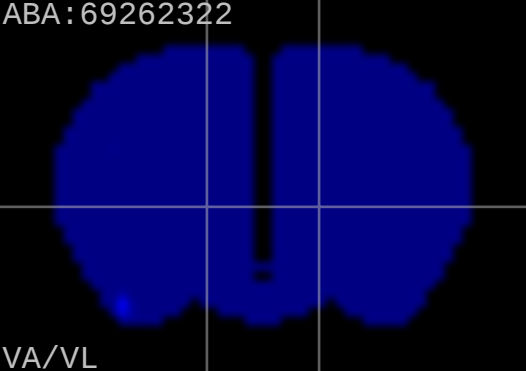

A coronal brain scan image, likely a PET or SPECT scan, showing a cross-section of the brain. The image is predominantly black, with a large, irregularly shaped blue region in the center, representing areas of increased metabolic or functional activity. A small, distinct blue spot is visible in the lower-left quadrant of the brain. The image is overlaid with a white grid consisting of a vertical line and a horizontal line intersecting at the center.