ABA:69289279

OB anterior

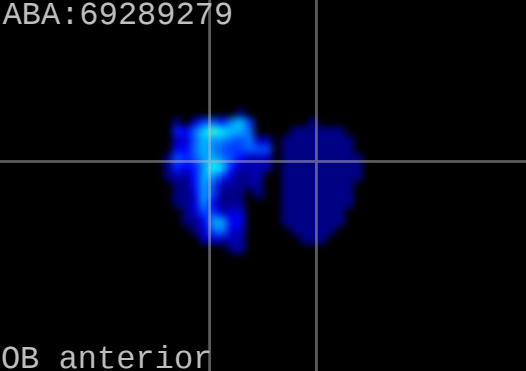

A PET scan image of a brain cross-section. A blue highlighted region is visible in the left hemisphere, centered around the midline. The image is overlaid with a white crosshair. The text 'ABA:69289279' is in the top left corner, and 'OB anterior' is in the bottom left corner.