ABA: 69352858

ventral S

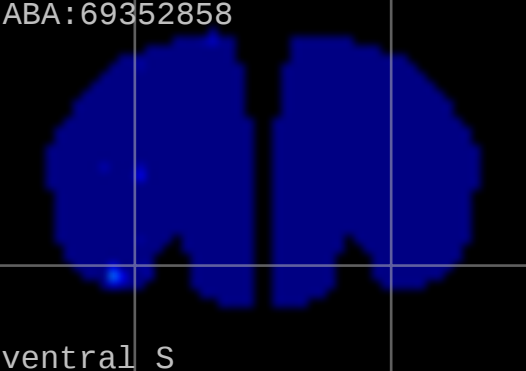

A coronal brain scan image, likely an MRI or PET scan, showing a cross-section of the brain. The image is predominantly black, with a blue highlighted region in the left hemisphere (viewer's left). The blue region is irregularly shaped, covering a significant portion of the left hemisphere. A white grid is overlaid on the image, with a vertical line passing through the center and a horizontal line passing through the middle. The text 'ABA: 69352858' is located in the top left corner, and 'ventral S' is located in the bottom left corner.