ABA: 69529292

LG

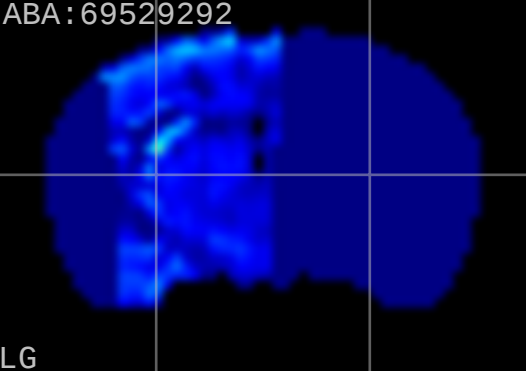

A brain scan image, likely an MRI or PET scan, showing a cross-section of a brain. A white crosshair is overlaid on the image. The left side of the image (patient's right) shows a blue highlighted region, possibly indicating a lesion or area of interest. The text 'ABA: 69529292' is in the top left corner, and 'LG' is in the bottom left corner.