ABA: 69540333

DM



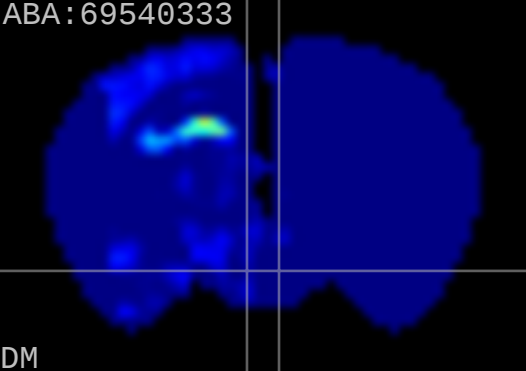

This is a brain scan image, likely a PET or SPECT scan, showing a cross-section of the brain. The image is divided into four quadrants by a vertical and a horizontal white line. The left hemisphere (viewer's left) shows a localized area of high activity, indicated by a yellow/green color, which is surrounded by a blue area. The right hemisphere (viewer's right) is entirely blue. The text 'ABA: 69540333' is in the top left corner, and 'DM' is in the bottom left corner.