ABA: 69608058

LH

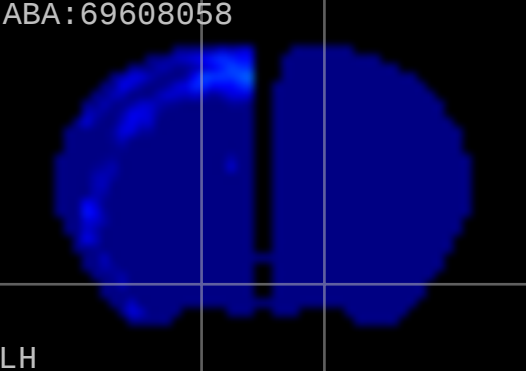

A coronal brain scan image, likely an MRI, showing a cross-section of the brain. The image is predominantly blue, indicating a specific region of interest or activation. A vertical white line runs down the center, representing the midline. A horizontal white line crosses the image, likely indicating the slice level. The text 'ABA: 69608058' is in the top left, and 'LH' is in the bottom left.