ABA: 69626564

CPu lateral

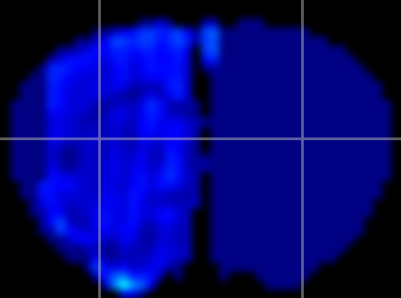

A coronal brain scan image, likely a PET or SPECT scan, showing a blue highlighted region in the left hemisphere. The image is overlaid with a white crosshair. The text 'ABA: 69626564' is in the top left, and 'CPu lateral' is in the bottom left.