ABA: 69672312

DM



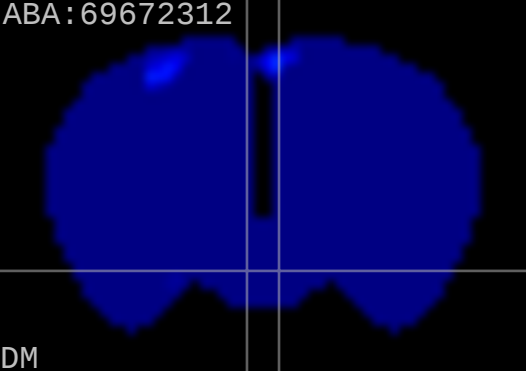

This image is a coronal brain scan, likely an MRI, showing a cross-section of the brain. The brain tissue is represented by a blue highlighted region against a black background. A vertical white line runs down the center of the image, representing the midline. A horizontal white line runs across the middle of the image, representing the slice level. The text 'ABA: 69672312' is located in the top left corner, and 'DM' is located in the bottom left corner. The brain structure shows typical anatomical features, including the cerebral hemispheres and the central sulci.