ABA: 69816583

VA/VL

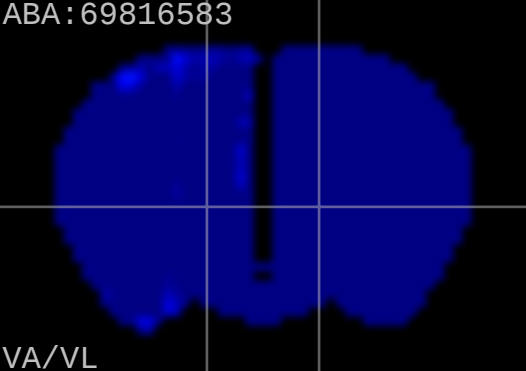

A coronal brain scan image, likely a PET or SPECT scan, showing a blue highlighted region in the left hemisphere. The image is overlaid with a white grid. The text "ABA: 69816583" is in the top left, and "VA/VL" is in the bottom left.