ABA: 69817880

VA/VL

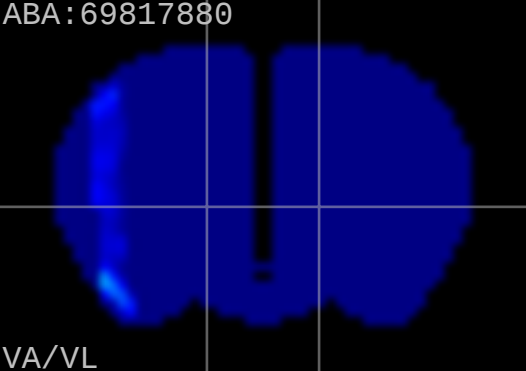

A brain scan image, likely a PET or SPECT scan, showing a cross-section of the brain. The image is predominantly blue, indicating low activity, with a distinct, brighter blue region on the left side (patient's right) suggesting increased metabolic or perfusion activity. A white grid is overlaid on the image, with a vertical line passing through the center and a horizontal line passing through the middle. The text 'ABA: 69817880' is located in the top left corner, and 'VA/VL' is in the bottom left corner.