ABA: 69818332

Arc



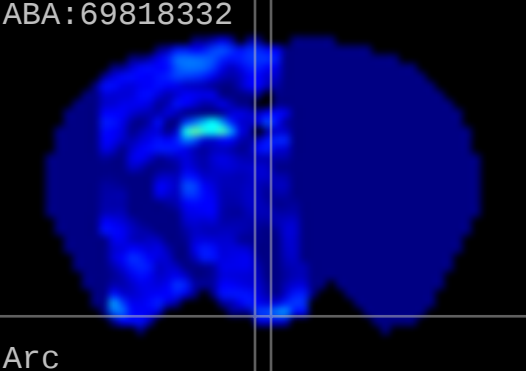

This is a coronal brain scan image, likely a PET or SPECT scan, showing a localized area of high intensity (yellow/green) in the left hemisphere, indicating a potential lesion or abnormality. The image is overlaid with a white crosshair.