ABA: 69838337

IC

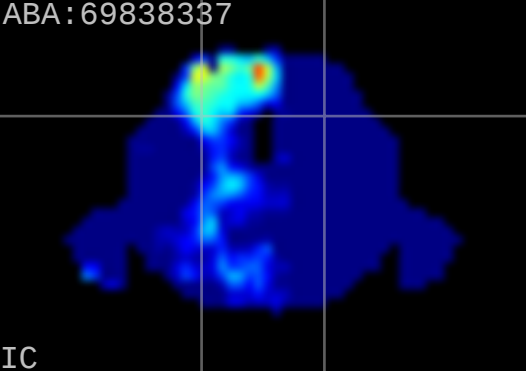

A brain scan image, likely a PET or SPECT scan, showing a localized area of high activity (yellow/red) in the upper central region, surrounded by blue areas. The image is overlaid with a white crosshair.