ABA:70218277

A anterior

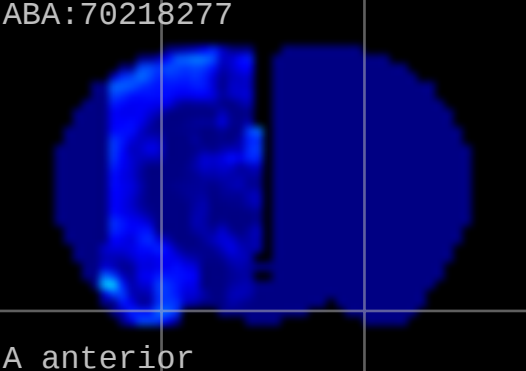

A blue brain scan image, likely a PET or SPECT scan, showing a cross-section of a brain. The image is centered on a black background. A vertical white line and a horizontal white line intersect at the center of the brain image. The text 'ABA:70218277' is located in the top left corner, and 'A anterior' is located in the bottom left corner.