ABA:70231224

VMH



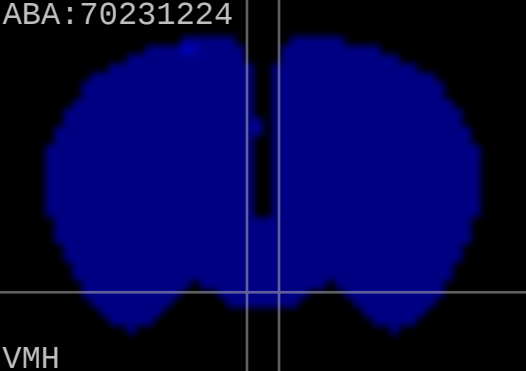

The image shows a coronal section of a rodent brain. A specific region in the medial prefrontal cortex is highlighted in blue. This region is located symmetrically on both sides of the midline, anterior to the corpus callosum. The rest of the brain slice is shown in grayscale. A white crosshair is centered on the brain slice.