ABA: 70303486

SC



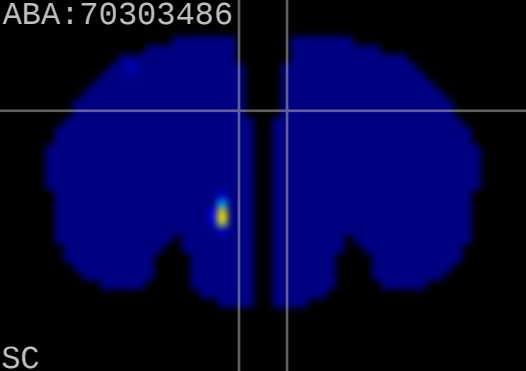

The image displays a coronal cross-section of a human brain. The brain tissue is represented in shades of blue, while the surrounding areas are black. A prominent, localized area of high activity, indicated by a yellow-to-white color gradient, is visible in the lower-left quadrant of the brain. The image is overlaid with a white grid consisting of a vertical line and a horizontal line that intersect at the center of the brain.