ABA:70429345

Cb lobe

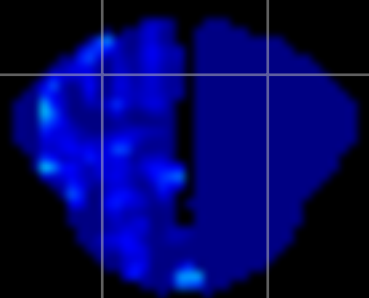

A brain scan image, likely an fMRI or PET scan, showing a cross-section of a brain. A specific region is highlighted in bright blue, indicating areas of increased activity or metabolic rate. The highlighted area is located in the posterior part of the brain, consistent with the cerebellum. The image is overlaid with a white grid. The text 'ABA:70429345' is in the top left, and 'Cb lobe' is in the bottom left.