ABA:70560265

LH

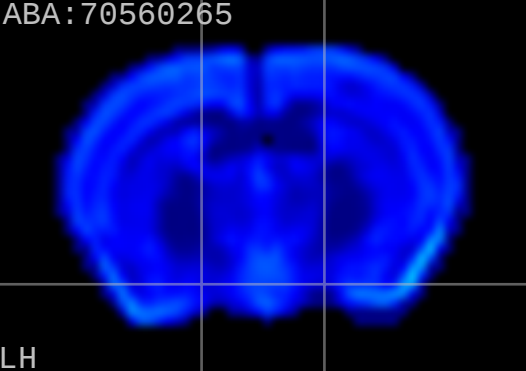

A coronal brain scan image, likely a PET or SPECT scan, showing a blue highlighted region in the left hemisphere. The image is overlaid with a white crosshair. The text 'ABA:70560265' is in the top left and 'LH' is in the bottom left.