ABA: 70919549

VMH



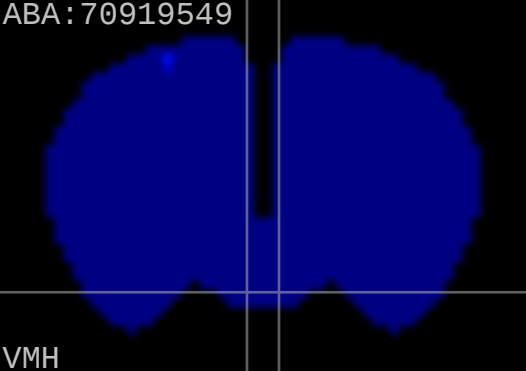

The image shows a coronal section of a brain. A large, irregularly shaped region in the left hemisphere is highlighted in a solid blue color. This region is located in the posterior part of the brain, roughly between the top and bottom of the image. The rest of the brain slice is black. A white crosshair is centered on the image, with a vertical line and a horizontal line intersecting at the center. The text 'ABA: 70919549' is in the top left corner, and 'VMH' is in the bottom left corner.