ABA:70928385

A anterior



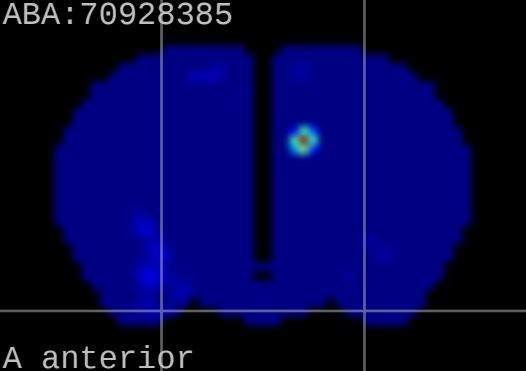

This is a PET scan image of a brain slice. The image shows a cross-section of the brain with a color scale ranging from blue (low activity) to yellow (high activity). A focal area of increased activity is visible in the right hemisphere, indicated by a yellow and red spot. The image is overlaid with a white grid. The text 'ABA:70928385' is in the top left, and 'A anterior' is in the bottom left.