ABA:71210520

MD



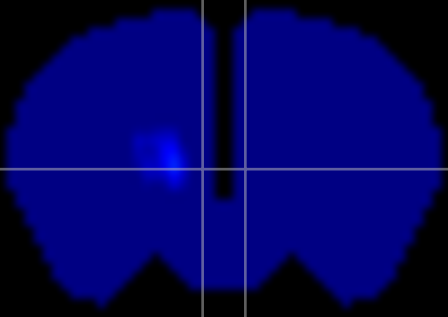

The image displays a blue, symmetrical brain scan or map. A prominent, bright blue spot is located in the center-left area. A vertical black line runs through the middle of the image, and a horizontal white line crosses it. The overall shape is roughly circular with some internal structure.