ABA: 71213222

DG

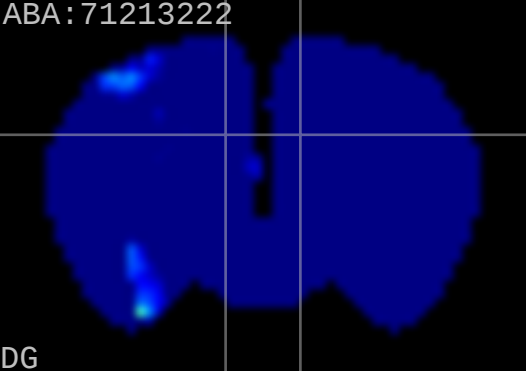

A brain scan image, likely a PET or SPECT scan, showing a cross-section of a brain. The image is predominantly black, with a blue highlighted region in the left hemisphere (viewer's left). The blue region is irregularly shaped and appears to be located in the posterior part of the brain, possibly involving the occipital lobe. The text 'ABA: 71213222' is in the top left corner, and 'DG' is in the bottom left corner. A white crosshair is visible over the image.