ABA: 71213235

SPa dorsal



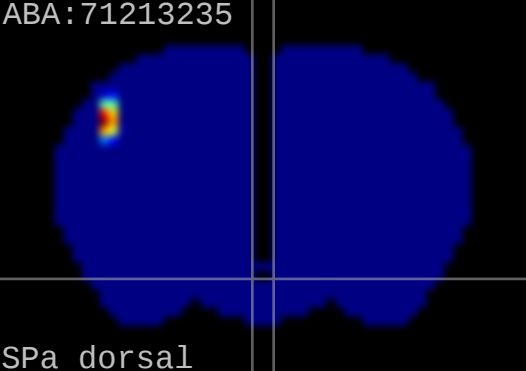

The image displays a brain scan, likely a PET or SPECT scan, showing a localized area of high activity (red/yellow) in the left hemisphere, with the rest of the brain in blue. The image is divided into four quadrants by a vertical and horizontal line. The text 'ABA: 71213235' is in the top left, and 'SPa dorsal' is in the bottom left.