ABA:71247657

CPu lateral

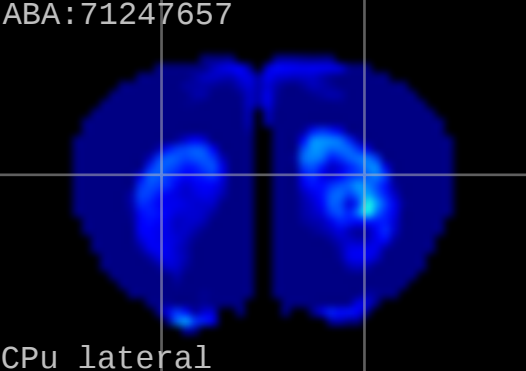

A coronal brain scan image, likely a PET or SPECT scan, showing two hemispheres. The image is predominantly blue, indicating signal intensity. A vertical line and a horizontal line intersect at the center of the brain. The text 'ABA:71247657' is located in the top left corner, and 'CPu lateral' is located in the bottom left corner.