ABA:71249743

A posterior

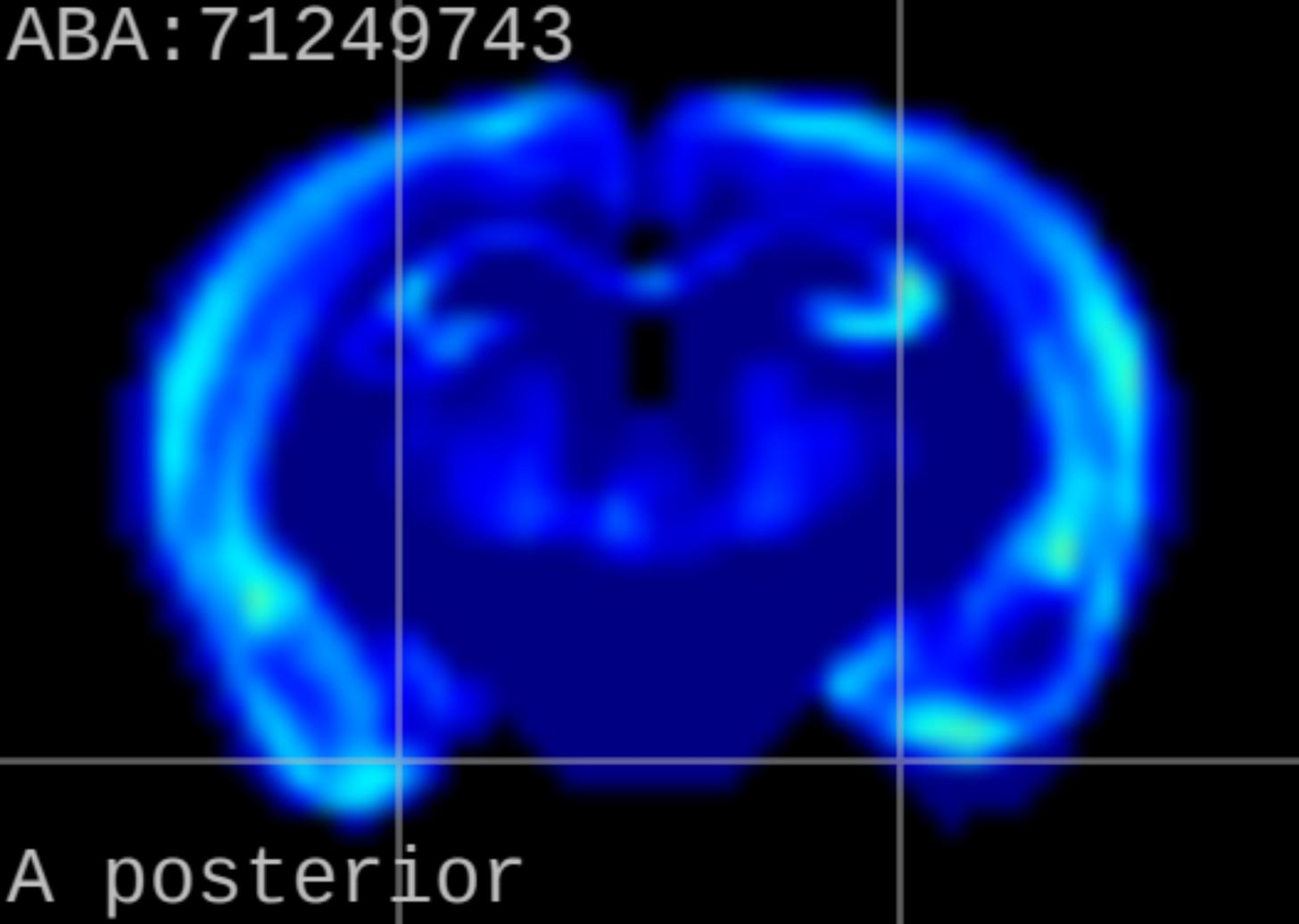

An axial brain scan image showing a posterior view. The image is predominantly blue, with a white crosshair overlaid. The text "ABA:71249743" is located at the top left, and "A posterior" is at the bottom left. The scan shows the internal structure of the brain, including the ventricles and surrounding tissue.