ABA: 71380971

ventral S

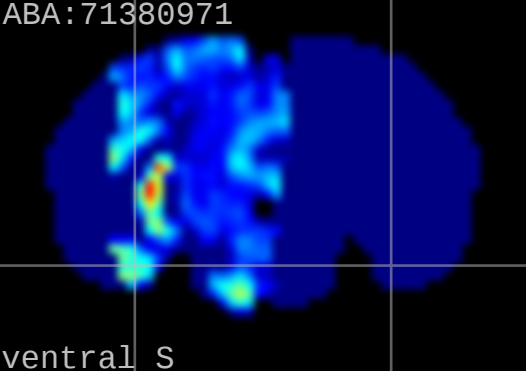

A brain scan image, likely a PET or SPECT scan, showing a localized area of high activity (red/yellow) in the ventral region, with the rest of the brain in blue. The image is labeled 'ABA: 71380971' at the top and 'ventral S' at the bottom.