ABA: 71495855

Cb lobe

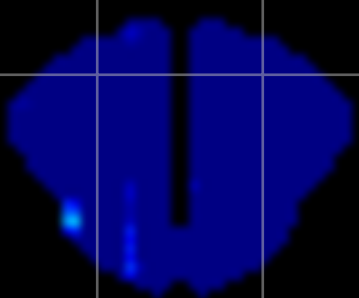

A brain scan image, likely an axial slice, showing a blue highlighted region in the cerebellar lobe. The image is overlaid with a white grid. The text "ABA: 71495855" is in the top left, and "Cb lobe" is in the bottom left. The blue region is located in the lower-left quadrant of the brain slice, with a small, brighter spot within it.