ABA: 71587899

Tg



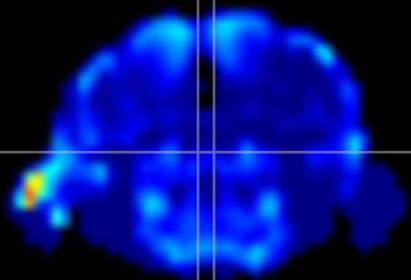

The image displays a brain scan, likely a PET or SPECT scan, with a color scale where blue represents low activity and yellow/orange represents high activity. A prominent, localized area of high activity is visible on the left side of the image, near the bottom. The rest of the brain area shown is predominantly blue, indicating lower levels of activity. A white crosshair is overlaid on the image, dividing it into four quadrants.