ABA:71656061

Cb lobe

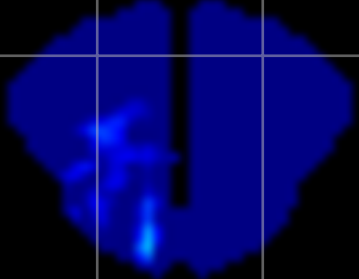

A brain scan image, likely an axial slice, showing a blue highlighted region in the cerebellum. The region is labeled 'Cb lobe' in the bottom left corner. The image is overlaid with a white grid. The text 'ABA:71656061' is in the top left corner.