ABA:71670710

MD



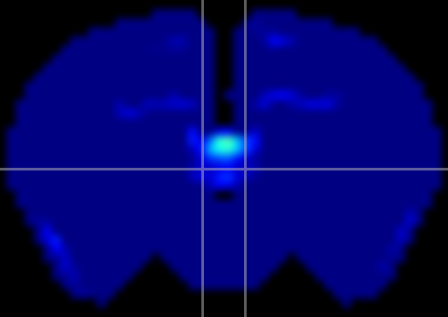

The image displays a cross-sectional view of a brain, likely from a magnetic resonance imaging (MRI) scan. The brain tissue is represented in shades of blue against a black background. A prominent, bright, yellowish-white spot is visible in the center of the brain, indicating a region of high signal intensity. This spot is located in the midline, possibly within the corpus callosum or a similar central structure. The brain's overall shape is roughly oval, with some internal structures visible as lighter blue areas. A thin white horizontal line and a thin white vertical line intersect at the center of the brain, forming a crosshair that aligns with the central bright spot.